



2



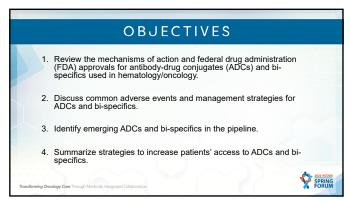

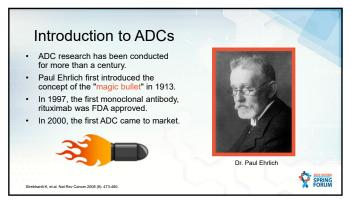

5

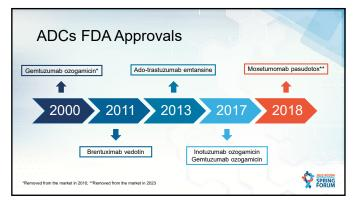

6

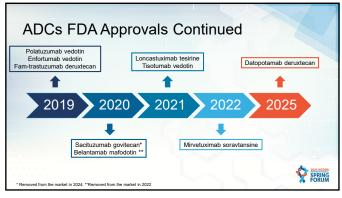

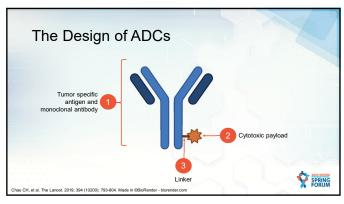

8

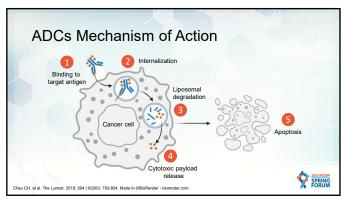

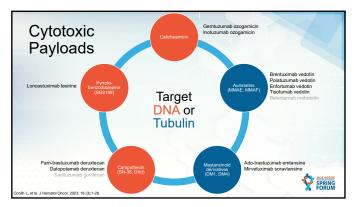



11

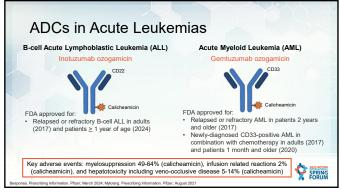



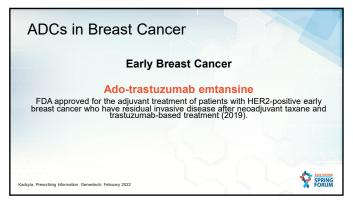

14

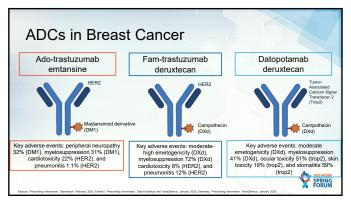



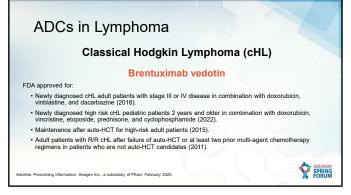

17

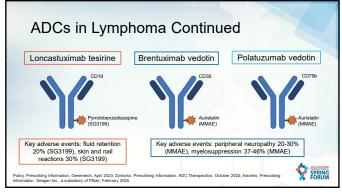



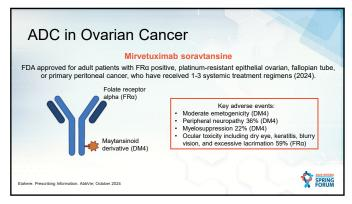

20



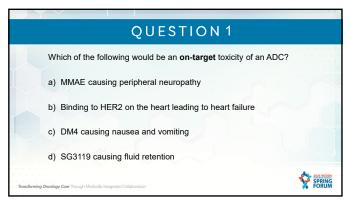

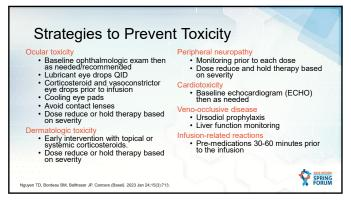

23

ADCs in the Pipeline							
ADC	Target	Payload	Most advance clinical phase	Disease			
Telisotuzumab adizutecan	c-MET	adizutecan	=	Metastatic colorectal cancer			
ARX517	PSMA	amberstatin- 269	Ш	Metastatic prostate cancer			
CMG901	Claudin 18.2	MMAE	=	Metastatic gastroesophageal and biliary cancers			
AZD8205	B7-H4	TOP1i	Ш	Advanced breast biliary, ovarian, endometrial, and squamous non-small cell lung cancers			
CX-2051	EpCAM	CAMP59	T.	Advanced solid tumors			
IBI3009	DLL3	TOP1i	-	Metastatic SCLC			

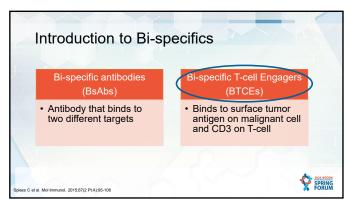

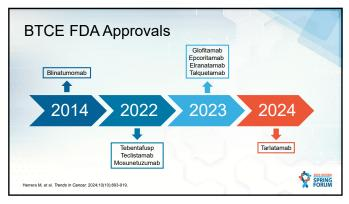

26

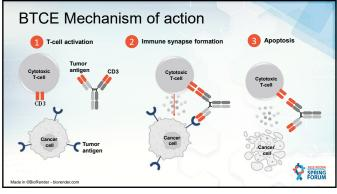

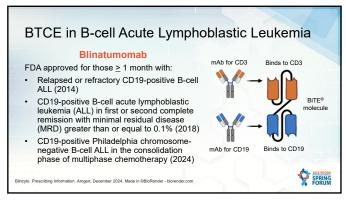

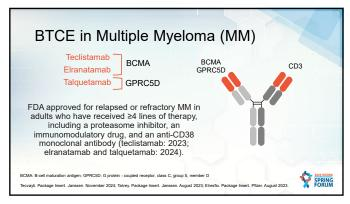

29

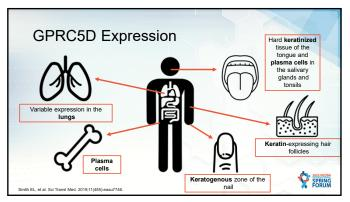

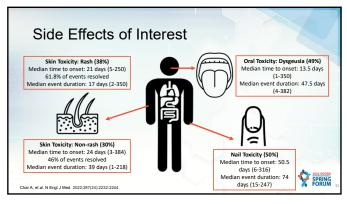



32

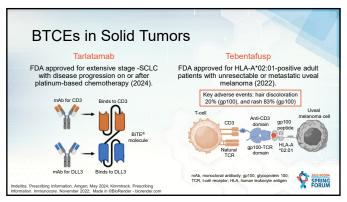

33

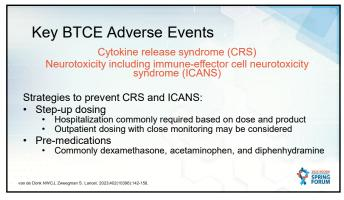

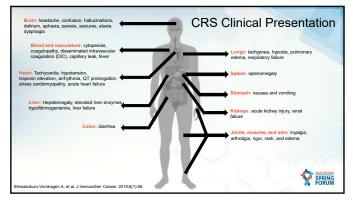

35



36

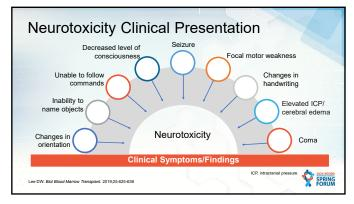

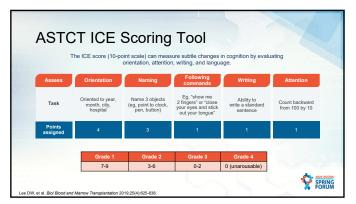

38

ASTCT Consensus ICANS Grading (Adults)							
Neurotoxicity Domain	Grade 1	Grade 2	Grade 3	Grade 4			
ICE Score	7-9	3-6	0-2	0 (unarousable)			
Level of consciousness	Awakens spontaneously	Awakens to voice	Awakens only to tactile stimulus	Unarousable or requires vigorous or repetitive tactile stimuli to arouse. Stupor or coma.			
Seizure	N/A	N/A	Any clinical seizure focal or generalized that resolves rapidly or nonconvulsive seizures on electroencephalogram that resolve with intervention.	Life-threatening prolonged seizure (>5 min); or repetitive clinical or electrical seizures without return to baseline in between.			
Motor Findings	N/A	N/A	N/A	Deep focal motor weakness such as hemiparesis or paraparesis.			
Elevated Intracranial pressure/cerebral edema	N/A	N/A	Focal/local edema on neuroimaging	Diffuse cerebral edema on neuroimaging; decerebrate o decorticate posturing; or cranial nerve VI palsy; or papilledema; or Cushing's triad.			





41



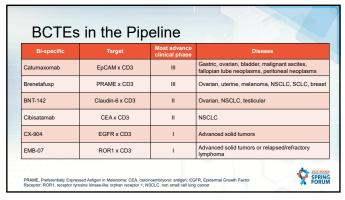



44



Technicians



46

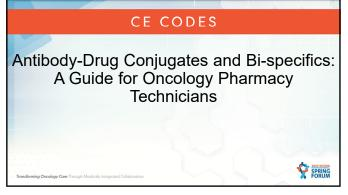

47